

LARRAZABAL MEDICAL CLINIC
OB-GYN ULTRASOUND SERVICES
33 CATAAG ST. ORMOC CITY, LEYTE
Tel. No. 946 210 1837

Name: DEEJAY LUMANAO

ATTENDING PHYSICIAN DR. LARRAZABAL

AGE 33Y.O.

DATE SEPT 16, 2022

LIP JAN 9, 2022

AOG 36WKS

EDC OCT 16, 2022

No of Fetuses SINGLETON
Presentation CEPHALIC
FHB 132/MI
Amn Fluid Index
Total AFI 14.5CM

BIOMETRY

BPD 8.8CM AOG 35W6D
HC 31.3CM AOG 35W5D
AC 29.8CM AOG 35W1D
FL 7.2CM AOG 35W3D
Ave - Ultrasonic Age 35W1D
Ultrasonic EDC OCT 16, 2022
EFW 2453G

NON BIOMETRIC PARAMETERS

Cerebellum
Colonic Grade II
Distal Fem. Ep.
Prox. Hum. Ep.

PLACENTA - LOCATION POSTERIOR

Grade II
Distance to Int. Os HIGH

FETAL ANATOMIC SURVEY

Lat Ventricles ☒
Trans Cereb. Diam.
Cisterna Magna
Post Nuchal Fold
4-C Heart ☒
Stomach ☒
Kidneys ☒
Spine ☒
3 Vessel Cord ☒
Bladder ☒

RATIOS

HC/BPD 78 (70-80%)
FL/AC 37 (20-40%)
HC/AC 1.03 (0.9-1.05%)
FL/BPD 79 (71-87%)

DIAGNOSIS:

PREGNANCY UTERINE, 35 WEEKS 1 DAY AOG. LIVE, SINGLETON IN CEPHALIC PRESENTATION. ADEQUATE AMNIOTIC FLUID VOLUME.

Signature: _____

GARDENIA Z. LARRAZABAL M.D.
F.P.O.G.S.; F.P.S.U.O.G

Thank you for your referral.



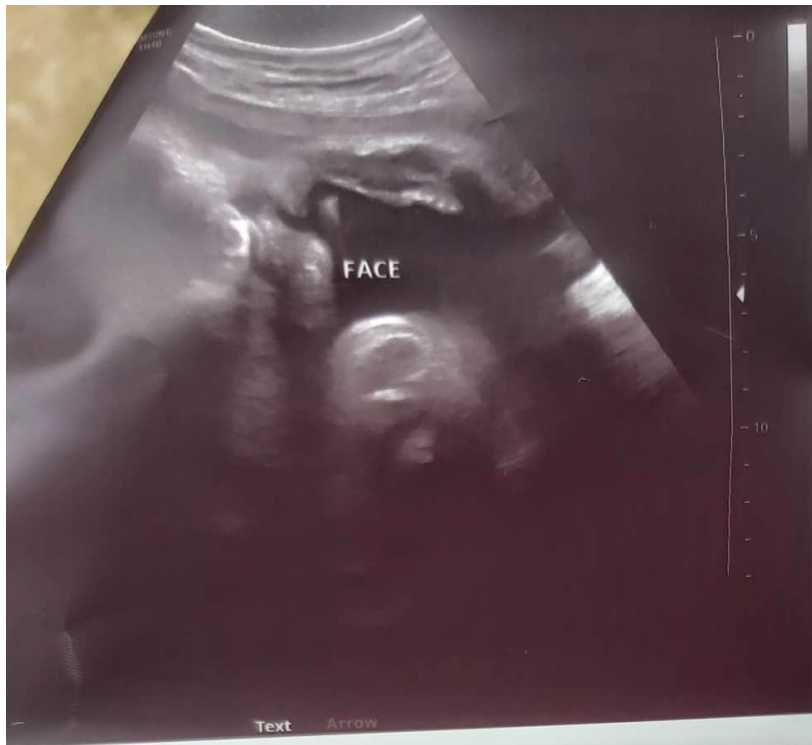

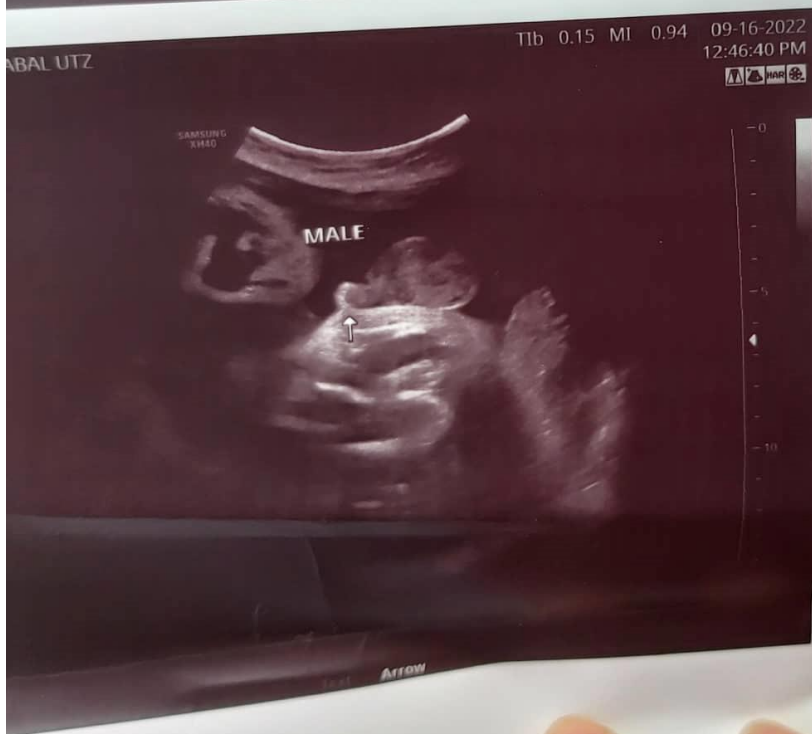

MEDICAL CLINIC
 DUND SERVICES
 MOC CITY, LEYTE
 210 1837

ACENTA - LOCATION P

Grade II

Distance to Int. Os H

TAL ANATOMIC SURVEY

Lat Ventricles

Trans Cereb. Diam.

Cisterna Magna

Post Nuchal Fold

LC Heart ✓

Stomach ✓

Kidneys ✓

Spine ✓

Cord ✓

PARAMETERS