

Patient ID:2025-06-11-0004

Sex:Female

Hospital:GREEN GOLD
MIRAMBEL MEDICAL CLINIC
AND ALLIED SERVICE

Patient Name:SIDAYA,IRISH

Age:34

Study Date:2025-06-11



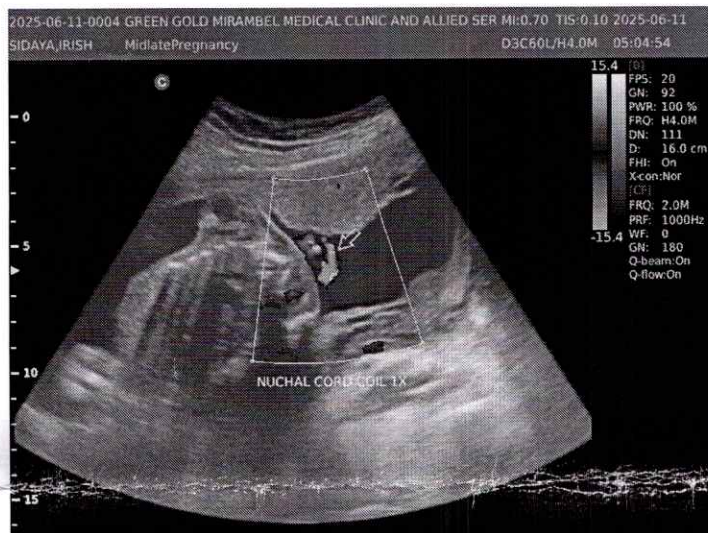

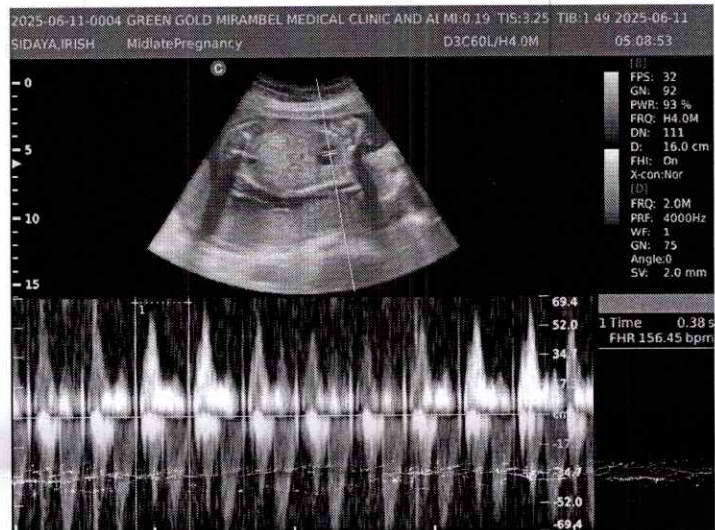

Patient ID:2025-06-11-0004

Sex:Female

Hospital:GREEN GOLD
MIRAMBEL MEDICAL CLINIC
AND ALLIED SERVICE

Patient Name:SIDAYA,IRISH

Age:34

Study Date:2025-06-11





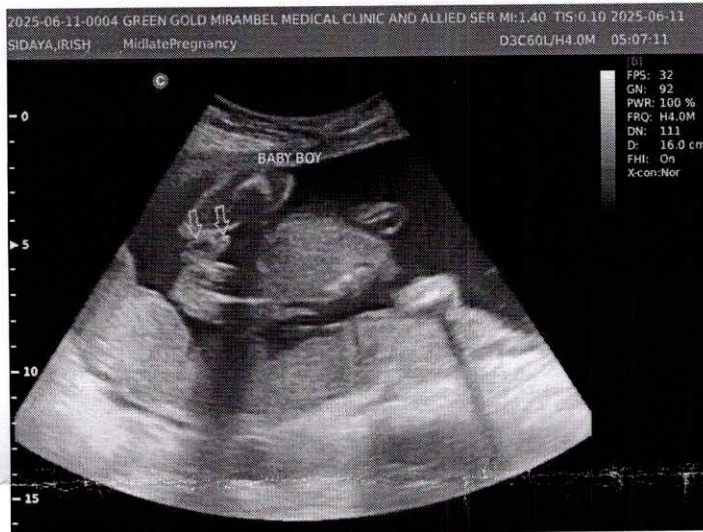

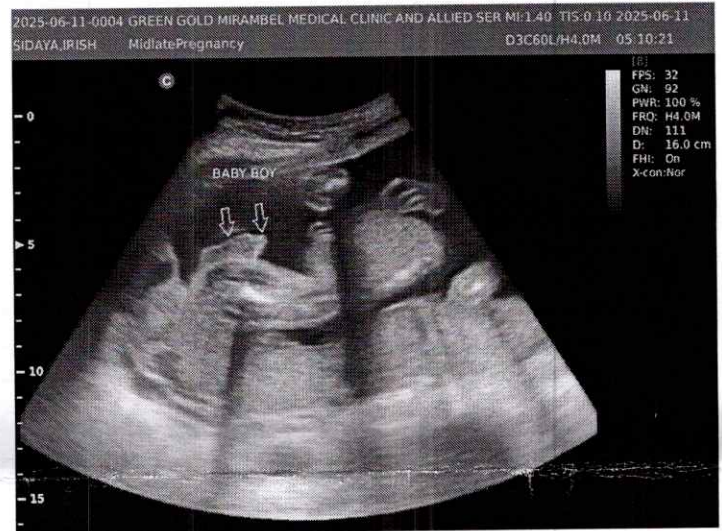

GREENGOLD MIRAMBEL MEDICAL CLINIC AND ALLIED SERVICE

17 Tres Martires St., Zone 13, Baybay City Leyte 6521

Tel No.: (053) 563-9545/ Email Address: greengold.medical@gmail.com

Date: JUNE 11, 2025

Name: **SIDAYA, IRISH**

Age: 34 y.o Sex: FEMALE Room no:

Requesting Physician:

Address: BRGY. STA. CRUZ BAYBAY CITY, LEYTE

OBSTETRIC ULTRASOUND

GENERAL SURVEY

No. of fetuses: one
Presentation: **CEPHALIC (OBLIQUE)**
Fetal heart rate: 156 beats per minute

PLACENTA

Location: POSTERIOR (LOW-LYNG)
Grade: GRADE-I

BIOMETRY

BPD	5.27	cm	22	w	2	d
HC	19.83	cm	21	w	4	d
AC	19.14	cm	23	w	2	d
FL	3.76	cm	22	w	3	d

AMNIOTIC FLUID INDEX

3.0	4.0
4.0	3.0

TOTAL
14.0 cm

BIOPHYSICAL PROFILE SCORE

Fetal Breathing	2
Fetal Movement	2
Fetal Tone	2
AFI	2

TOTAL 8/8

Average Ultrasound Age (AUA): 22 w 2 d
Ultrasound EDD: **OCTOBER 13, 2025** (+/- 2 WEEKS)
Sonographic EFW: **569.92** grams
Remarks:

DIAGNOSIS

SINGLE LIVE INTRAUTERINE PREGNANCY, CEPHALIC (OBLIQUE) PRESENTATION (AT TIME OF SCAN)

22 WEEKS AND 2 DAYS BY FETAL BIOMETRY

LOW LYING PLACENTA, POSTERIOR GRADE-I

ADEQUATE AMNIOTIC FLUID VOLUME (AFV - 14.0 cm)

ACTIVE FETAL MOVEMENTS AND GOOD CARDIAC ACTIVITY (Fetal Heart rate - 156 beats per minute)

Ultrasound Estimated Date of Delivery: OCTOBER 13, 2025 (+/- 2 WEEKS)

THERE IS EVIDENCE OF NUCHAL CORD COIL 1x


DR. AZULENA P. MIRAMBEL, FPOGS
OB-GYNE/Sonologist

NOTE:

The above described results are based on sonologic findings and should be correlated with clinical findings and other ancillary procedures