

Patient ID:2022-10-26-0007

Sex:Female

Hospital:GREEN GOLD
MIRAMBEL MEDICAL CLINIC
AND ALLIED SERVICE

Patient Name:TAMBIS,MARIA LOVELLA

Age:39

Study Date:2022-10-26



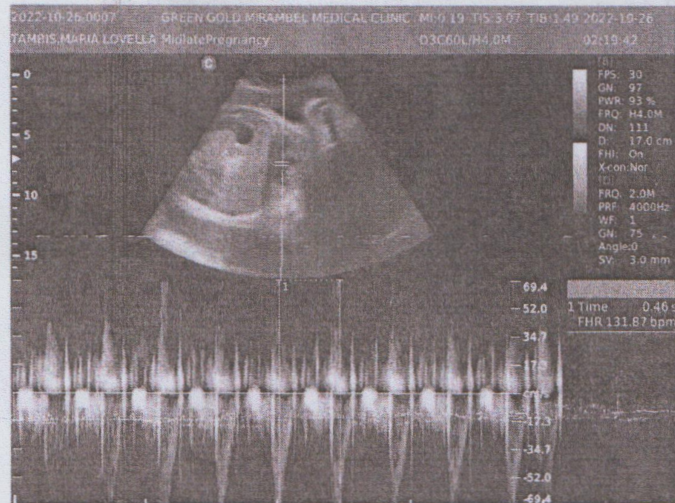

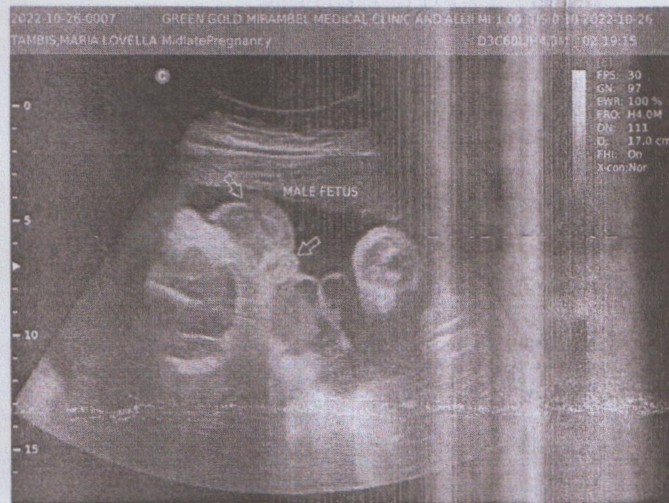

AMNIOTIC FLUID INDEX



GREENGOLD MIRAMBEL MEDICAL CLINIC AND ALLIED SERVICE

17 Tres Martires St., Zone 13, Baybay City Leyte 6521

Tel No.: (053) 563-9545/ Email Address: greengold.medical@gmail.com

Date: OCTOBER 26, 2022

Name: **TAMBIS, MARIA LOUELLA**

Age: 39 y.o

Sex: FEMALE

Room no:

Requesting Physician:

Address: VSU BAYBAY CITY, LEYTE

OBSTETRIC ULTRASOUND

GENERAL SURVEY

No. of fetuses: *one*
Presentation: *CEPHALIC*
Fetal heart rate: *131 beats per minute*

PLACENTA

Location: POSTERIOR
Grade: EARLY GRADE III

BIOMETRY

BPD	9.26	cm	38	w	4	d
HC	31.51	cm	33	w	0	d
AC	32.87	cm	36	w	4	d
FL	7.04	cm	38	w	2	d

AMNIOTIC FLUID INDEX

3.0	4.0	TOTAL 14.0 cm
4.0	3.0	

BIOPHYSICAL PROFILE SCORE

Fetal Breathing	2
Fetal Movement	2
Fetal Tone	2
AFI	2
TOTAL	8/8

Average Ultrasound Age (AUA): **36 w 4 d**
Ultrasound EDD: **NOVEMBER 19, 2022 (+/- 2 WEEKS)**
Sonographic EFW: **3010.05** grams
Remarks:

DIAGNOSIS

SINGLE LIVE INTRAUTERINE PREGNANCY, CEPHALIC PRESENTATION (AT TIME OF SCAN)

36 WEEKS AND 4 DAYS BY FETAL BIOMETRY

HIGH LYING PLACENTA, POSTERIOR EARLY GRADE-III

ADEQUATE AMNIOTIC FLUID VOLUME (AFV -14.0 cm)

ACTIVE FETAL MOVEMENTS AND GOOD CARDIAC ACTIVITY (Fetal Heart rate - 131 beats per minute)

Ultrasound Estimated Date of Delivery: NOVEMBER 19, 2022 (+/- 2 WEEKS)


DR. AZUCENA P. MIRAMBEL, FPOGS
OB-GYNE/Sonologist

NOTE:

The above described results are based on sonologic findings and should be correlated with clinical findings and other ancillary procedures