



GREENGOLD MIRAMBEL MEDICAL CLINIC AND ALLIED SERVICE

17 Tres Martires St., Zone 13, Baybay City Leyte 6521
Tel No.: (053) 563-9545/ Email Address: greengold.medical@gmail.com

Date: FEBRUARY 06, 2025

Name: MILLEZA, DYANA ROSE

Age: 29 y.o Sex: FEMALE Room no:

Requesting Physician:

Address: BRGY. GABAS BAYBAY CITY, LEYTE

OBSTETRIC ULTRASOUND

GENERAL SURVEY

No. of fetuses: one
Presentation: CEPHALIC
Fetal heart rate: 139 beats per minute

PLACENTA

Location: ANTERIOR (LOW-LYING)
Grade: GRADE-I

BIOMETRY

BPD	5.95	cm	24	w	4	d
HC	22.87	cm	24	w	1	d
AC	19.27	cm	23	w	3	d
FL	4.02	cm	23	w	3	d

AMNIOTIC FLUID INDEX

3.0	4.0	TOTAL 14.0 cm
4.0	3.0	

BIOPHYSICAL PROFILE SCORE

Fetal Breathing	2
Fetal Movement	2
Fetal Tone	2
AFI	2
TOTAL	8/8

Average Ultrasound Age (AUA): 23 w 6 d
Ultrasound EDD: MAY 30, 2025 (+/- 2 WEEKS)
Sonographic EFW: 618.35 grams
Remarks:

DIAGNOSIS

SINGLE LIVE INTRAUTERINE PREGNANCY, **CEPHALIC** PRESENTATION (AT TIME OF SCAN)
23 WEEKS AND 6 DAYS BY FETAL BIOMETRY
LOW LYING PLACENTA, **ANTERIOR GRADE-I**
ADEQUATE AMNIOTIC FLUID VOLUME (AFV - 14.0 cm)
ACTIVE FETAL MOVEMENTS AND GOOD CARDIAC ACTIVITY (Fetal Heart rate - 139 beats per minute)
Ultrasound Estimated Date of Delivery: MAY 30, 2025 (+/- 2 WEEKS)
THERE IS EVIDENCE OF NUCHAL CORD COIL 2x


DR. AZUCENA P. MIRAMBEL, FPOGS
OB-GYNE/Sonologist

NOTE:

The above described results are based on sonologic findings and should be correlated with clinical findings and other ancillary procedures

Patient ID:2025-02-06-0002

Sex:Female

Hospital:GREEN GOLD
MIRAMBEL MEDICAL CLINIC
AND ALLIED SERVICE

Patient Name:MILLEZA,DYANA ROSE

Age:29

Study Date:2025-02-06



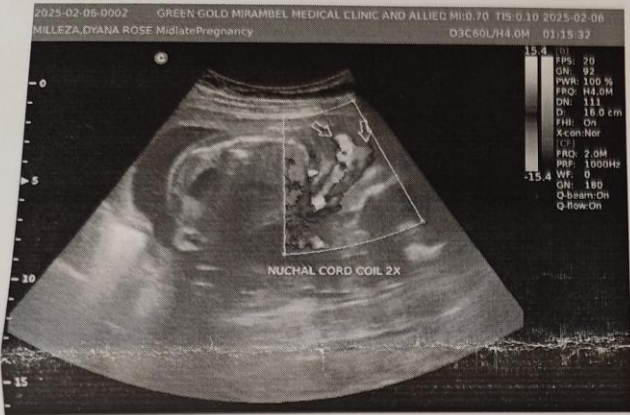

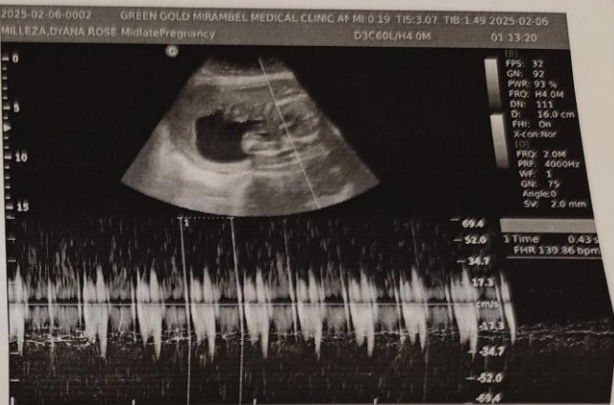

Patient ID:2025-02-06-0002

Sex:Female

Hospital:GREEN GOLD
MIRAMBEL MEDICAL CLINIC
AND ALLIED SERVICE

Patient Name:MILLEZA,DYANA ROSE

Age:29

Study Date:2025-02-06

