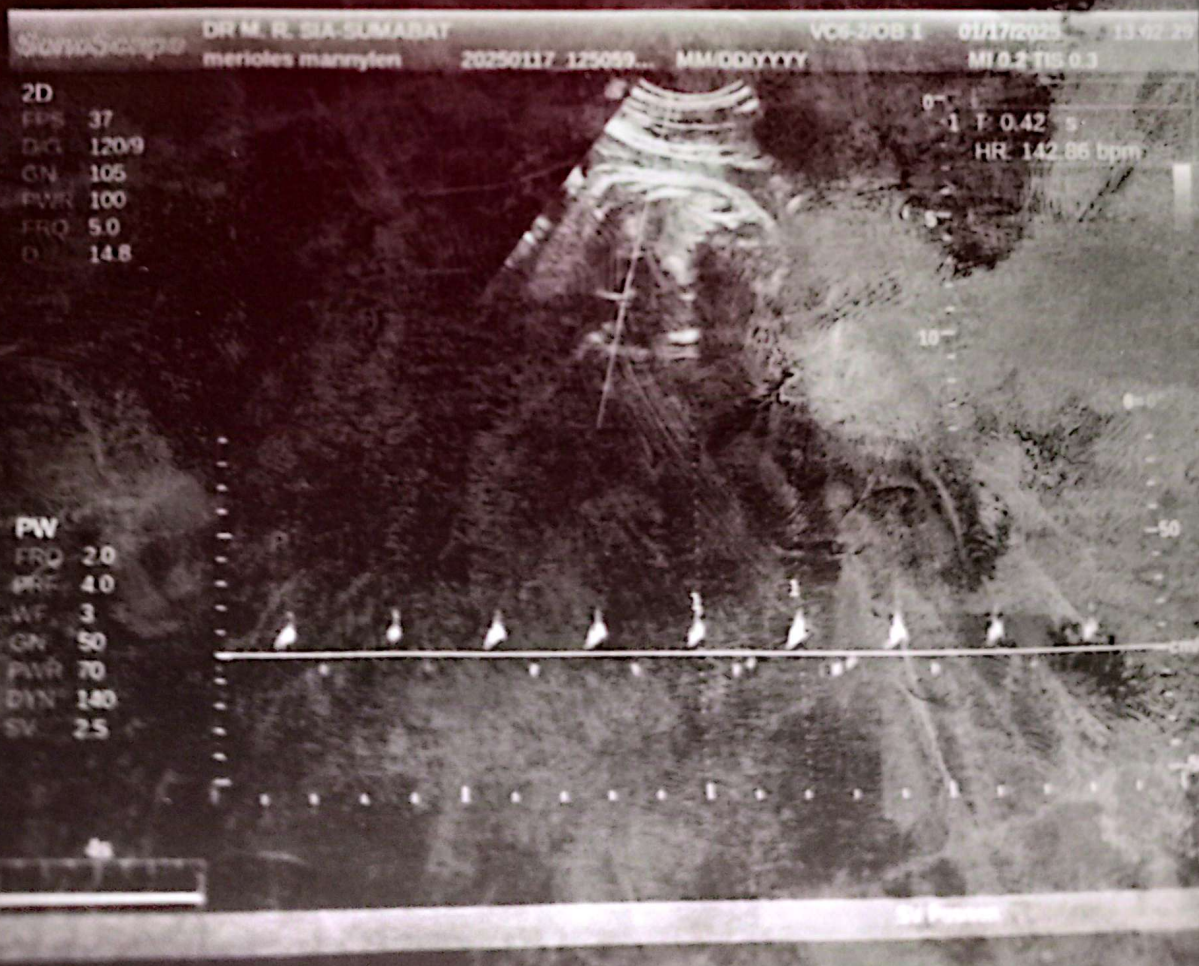
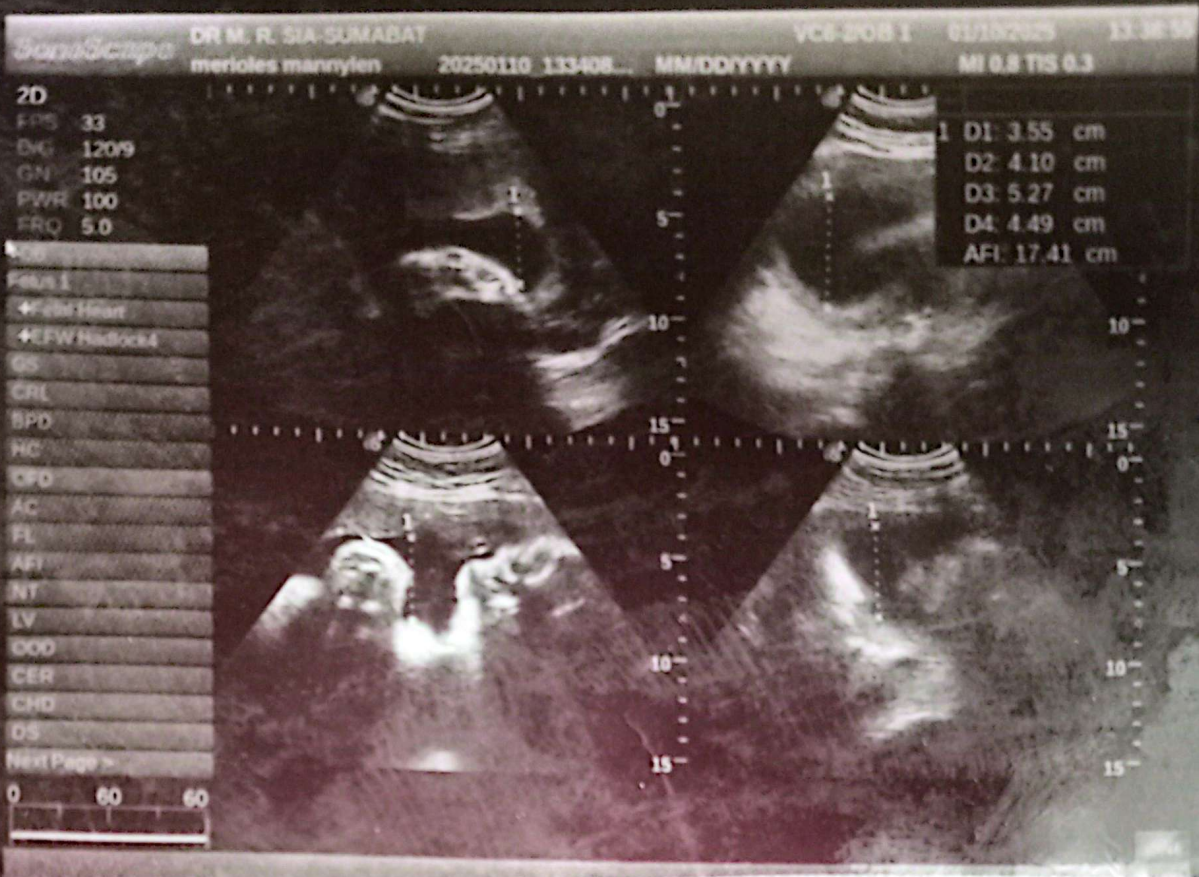








# MATERNAL-FETAL ULTRASOUND CENTER

Bonifacio St., Ormoc City  
Tel No. 0915 143 2683/0920 562 2675

## BIOMETRY

|                      |  |                                                                                   |  |           |  |                  |  |
|----------------------|--|-----------------------------------------------------------------------------------|--|-----------|--|------------------|--|
| Referring Physician  |  | Old Patient                                                                       |  | Date:     |  | January 10, 2025 |  |
| Name:                |  | MERIOLES, MANNYLEN                                                                |  | Age:      |  | 33               |  |
| EDD by EUTZ:         |  | January 31, 2025                                                                  |  | OB Score: |  | G1P0             |  |
| Clinical Impression: |  | Pregnancy uterine 37 weeks age of gestation by ultrasound, cephalic, not in labor |  |           |  |                  |  |

|                                 |                                |                                                                       |           |
|---------------------------------|--------------------------------|-----------------------------------------------------------------------|-----------|
| Presentation                    | Cephalic                       | Number of Fetus:                                                      | Singleton |
| BIOMETRY:                       |                                |                                                                       |           |
| Fetal heart activity            | 137 beats per minute           |                                                                       |           |
| Biparietal Diameter (BPD)       | 8.2 cm                         | 36 4/7                                                                | weeks     |
| Occipito-Frontal Diameter (OFD) | 10.2 cm                        |                                                                       |           |
| Cephalic Index (CI)             | 80 %                           |                                                                       |           |
| Head Circumference (HC)         | 35.5 cm                        | 36 2/7                                                                | weeks     |
| Femoral Length (FL)             | 6.1 cm                         | 36                                                                    | weeks     |
| Distal Femoral Epiphysis (DFE)  | 0.5 cm                         |                                                                       |           |
| Abdominal Circumference (AC)    | 33.4 cm                        | 36 4/7                                                                | weeks     |
| Estimated Fetal Weight (EFW):   | 2859 grams                     | 10 <sup>th</sup> -90 <sup>th</sup> percentile: 2250-3325 grams<br>AGA |           |
| Placental location and grade    | anterior, high-lying, grade II |                                                                       |           |
| Amniotic Fluid Index (AFI)      | 3.5 cm                         | 5.2 cm                                                                | 17.4 cm   |
|                                 | 4.1 cm                         | 4.4 cm                                                                |           |

### IMPRESSION:

- Single live intrauterine pregnancy, in cephalic presentation, with good cardiac and somatic activities.
- 36 Weeks and 2 days age of gestation by fetal biometry.
- Placenta is anterior, high-lying, grade II.
- Adequate amniotic fluid volume.
- Sonographic estimated fetal weight is appropriate for gestational age.

  
**Maria Ramona C. Sia-Sumabat, MD, FPOGS, FPSMFM, FPSUOG**  
OB-GYN ULTRASOUND SUBSPECIALIST/PERINATOLOGIST

*Thank you for the referral!*

*Note: The above descriptions are based on sonologic interpretation and should be correlated with clinical findings.*