

ale

Hospital: GREEN GOLD
MIRAMBEL MEDICAL CLINIC
AND ALLIED SERVICE

Study Date: 2023-09-11

2023-09-11-0004 GREEN GOLD MIRAMBEL MEDICAL CLINIC AND ALLIED 'MI:1.20 TIS:0.10 2023-09-11
CAINGCOY, KIMBERLY MidlatePregnancy

D3C60L/H4.0M 00:41:12

[B]
FPS: 32
GN: 97
PWR: 100 %
FRQ: H4.0M
DN: 111
D: 16.0 cm
FH: On
X-con: Nor

BABY BOY





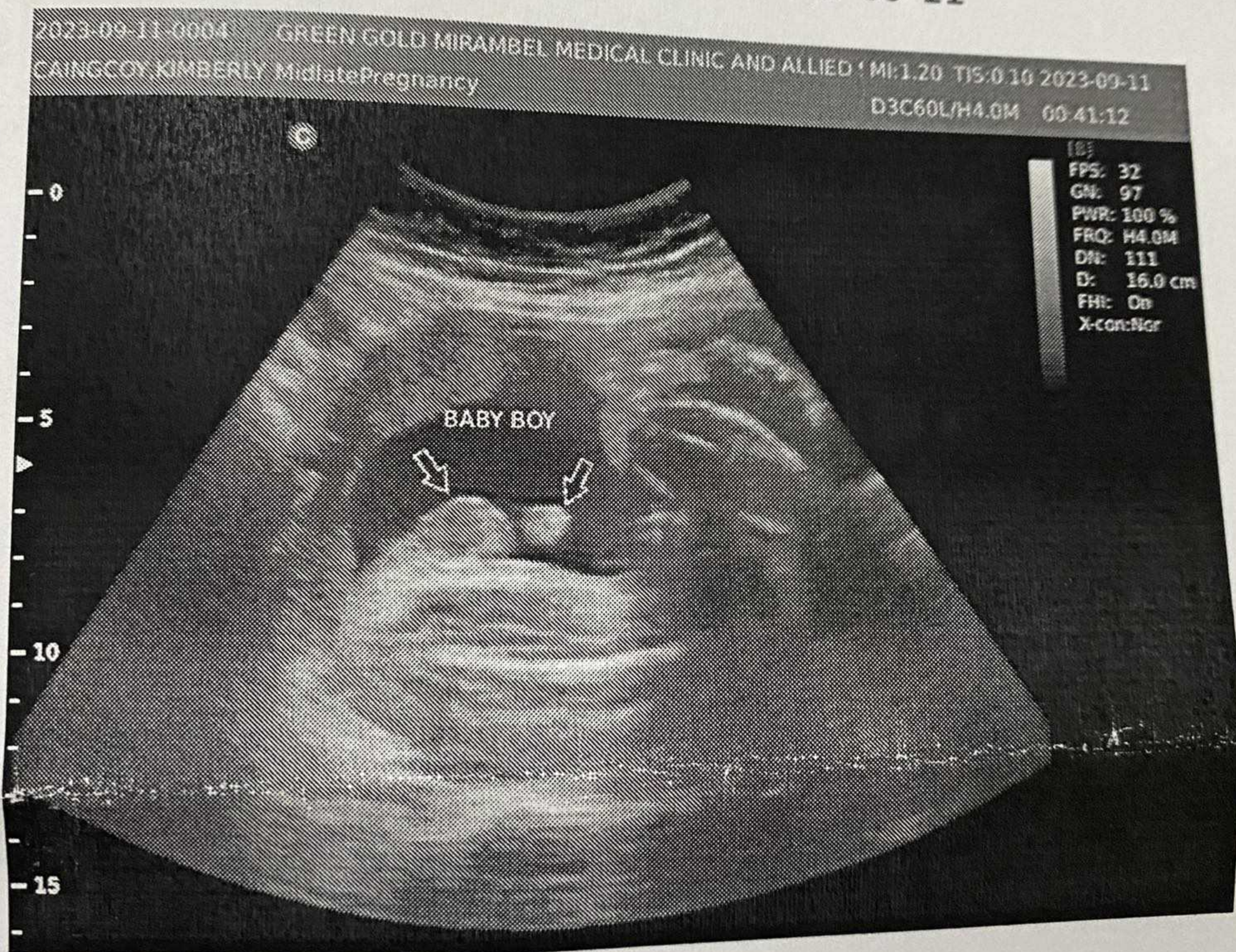

GREENGOLD MIRAMBEL MEDICAL CLINIC AND ALLIED SERVICE

17 Tres Martires St., Zone 13, Baybay City Leyte 6521

Tel No.: (053) 563-9545/ Email Address: greengold.medical@gmail.com

Date: SEPTEMBER 11, 2023

Name: CAINGCOY, KIMBERLY

Age: 28 y.o Sex: FEMALE

Requesting Physician:

Address: BRGY. GABAS BAYBAY CITY, LEYTE

OBSTETRIC ULTRASOUND

GENERAL SURVEY

No. of fetuses: one
Presentation: CEPHALIC
Fetal heart rate: 150 beats per minute

PLACENTA

Location: ANTERIOR
Grade: GRADE-I

BIOMETRY

BPD	7.75	cm	31	w	2	d
HC	27.11	cm	28	w	0	d
AC	25.50	cm	29	w	1	d
FL	5.69	cm	30	w	1	d

AMNIOTIC FLUID INDEX

3.0	4.0	TOTAL 14.0 cm
4.0	3.0	

BIOPHYSICAL PROFILE SCORE

Fetal Breathing	2
Fetal Movement	2
Fetal Tone	2
AFI	2
TOTAL	8/8

Average Ultrasound Age (AUA): 29 w 4 d
Ultrasound EDD: NOVEMBER 23, 2023 (+/- 2 WEEKS)
Sonographic EFW: 1489.94 grams
Remarks:

DIAGNOSIS

SINGLE LIVE INTRAUTERINE PREGNANCY, **CEPHALIC** PRESENTATION (AT TIME OF SCAN)
29 WEEKS AND 4 DAYS BY FETAL BIOMETRY
HIGH LYING PLACENTA, **ANTERIOR GRADE-I**
ADEQUATE AMNIOTIC FLUID VOLUME (AFV - 14.0 cm)
ACTIVE FETAL MOVEMENTS AND GOOD CARDIAC ACTIVITY (Fetal Heart rate - 150 beats per minute)
Ultrasound Estimated Date of Delivery: **NOVEMBER 23, 2023 (+/- 2 WEEKS)**
THERE IS EVIDENCE OF NUCHAL CORD COIL 1x

DR. AZUCENA P. MIRAMBEL, FPOGS
OB-GYNE/Sonologist

NOTE:

The above described results are based on sonologic findings and should be correlated with clinical findings and other ancillary procedures